American Trypanosomiasis

Chagas Disease, New World Trypanosomiasis, South American Trypanosomiasis, Mal de Chagas, Chagas-Mazza Disease

Last Updated: June 2017



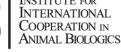

IOWA STATE UNIVERSITY College of Veterinary Medicine



OIE Collaborating Centre for

- Diagnosis of Animal Disease and
- Vaccine Evaluation in the AmericasDay-One Veterinary Competencies





Importance

American trypanosomiasis (Chagas disease) is an important cause of human heart disease, megaesophagus and megacolon in Latin America, where the causative organism, *Trypanosoma cruzi*, is endemic. While this organism occasionally causes an acute illness, most people do not realize they are infected until several years or decades later, when some develop a chronic medical condition. Antiparasitic treatment is most effective in the acute stages of the infection, and may be ineffective once this period has passed. In addition to humans, *T. cruzi* can infect many other mammals and marsupials, some of which act as reservoir hosts. Clinical cases have been reported mainly in dogs and captive non-human primates, with few illnesses documented in other species. However, cases in animals might be underdiagnosed.

Chagas disease is usually transmitted by the bites of triatomine insects, also known as "kissing bugs." These insects or their feces can also contaminate foods such as fruit juices, resulting in foodborne, sometimes life-threatening, outbreaks of acute Chagas disease in people. In South and Central America and parts of North America, *T. cruzi* cycles between triatomines in the environment and wild or domesticated animals. Some triatomine species occur in the wild, or invade human homes only opportunistically; others have adapted to live within substandard dwellings, where they hide in cracks during the day and emerge to feed on people and animals at night. Campaigns to eliminate triatomines in domestic cycles, together with diagnostic testing to prevent congenital or blood transfusion associated infections, are gradually reducing the incidence of Chagas disease in Latin America. However, this disease has become an increasing problem in non-endemic regions, where infections may not be recognized in immigrants and travelers, and where the few effective drugs may not be widely available.

Etiology

Chagas disease results from infection with the protozoan parasite *Trypanosoma cruzi cruzi* (or *T. cruzi sensu lato*), a member of the family Trypanosomatidae. This organism is widely referred to as "*T. cruzi*," without indication of the subspecies. Another subspecies, *T. cruzi marinkellei*, occurs in bats but is not known to infect other animals.

Historically, *T. cruzi s.l.* was divided into two major groups, I and II, for epidemiological purposes, with further subdivisions in group II. Since 2009, it has been classified into several genotypes, also called discrete typing units (DTUs). Currently, there are seven recognized DTUs, TcI through TcVI and the bat-associated genotype Tcbat/ TcVII. Some DTUs may predominate in certain sylvatic or domestic cycles or occur in different geographic areas, and some might have a tendency to cause different syndromes; however, this is still incompletely understood. Mixed infections with more than one DTU are common. All DTUs including Tcbat can infect humans.

Species Affected

T. cruzi has been detected in more than 150 species of mammals and marsupials, which appear to be widely susceptible to infection. It is known to infect carnivores (e.g., dogs, cats, wild canids and felids), livestock (pigs, sheep, goats, horses), lagomorphs, raccoons (*Procyon lotor*, *P. cancrivorus*), coatis (*Nasua nasua*, *Nasua narica*), skunks, numerous rodents, bats, xenarthra (anteaters, armadillos and sloths) and non-human primates, among others. Clinical cases have mainly been reported in dogs and captive non-human primates; however, evidence of pathology or clinical signs have been documented rarely in other species, including a horse, cats and a captive hedgehog (*Atelerix albiventris*). Birds, reptiles and fish seem to be refractory to infection.

Which hosts act as reservoirs is still debated and may vary between ecosystems. Some proposed reservoir hosts include opossums (*Didelphis marsupialis* and *D. virginiana*), armadillos of the genus *Dasypus*, raccoons, coatis, bats, certain primates such as the golden lion Tamarin (*L. rosalia*), rodents (e.g., woodrats [*Neotoma* sp.] in California), dogs, cats and domesticated guinea pigs.

Zoonotic potential

T. cruzi affects humans. People are also involved in maintaining this organism in domestic transmission cycles.

Geographic Distribution

T. cruzi is endemic in the Americas from the U.S. to Chile and central Argentina. In the U.S., this parasite has been found in triatomines in approximately the southern half of the country and California. Imported human infections also occur in non-endemic regions. Triatomine insects that might have the potential to transmit this organism have been described in Africa, parts of Asia, and northern Australia, but *T. cruzi* is not currently endemic in any of these regions,

Transmission and Life Cycle

Chagas disease is a vector-borne illness transmitted primarily by triatomine insects, which are also called reduviid insects, "kissing beetles/ bugs" or "assassin bugs." More than 130 species of triatomines appear to be capable of transmitting *T. cruzi* with varying efficiency. The most important species belong to the genera *Triatoma*, *Rhodnius* and *Panstrongylus*, but other genera are also significant in some areas.

T. cruzi completes its life cycle by cycling between these insects and vertebrate hosts. Triatomines sometimes live in close association with a host species (e.g., in the nests of coatis); however, they will opportunistically bite other animals or people. In the sylvatic (wild) cycle, T. *cruzi* cycles between wildlife and triatomine insects in a variety of habitats. These triatomines sometimes invade houses or outbuildings when they are attracted to light, heat or certain odors. A domestic transmission cycle also exists in Mexico and parts of Central and South America. In this cycle, some triatomine species have colonized primitive adobe, grass and thatched houses, resulting in continuous transmission between humans and insects. Certain vectors such as T. infestans primarily exist in such domestic cycles. There are also transmission cycles between triatomine insects and domesticated animals (peridomestic cycles). Other insects might transmit T. cruzi occasionally but their significance is still unclear. Bedbugs (Cimex lectularius) were shown to be competent vectors in the laboratory, and blood-sucking lice were infected in a captive primate facility.

In its mammalian host, *T. cruzi* occurs in the blood as trypomastigotes (extracellular nondividing forms) and in cells as amastigotes (replicative forms). Insects acquire trypomastigotes via a blood meal. After 2-4 weeks of development, some of the parasites migrate to the insect's hindgut, where they are transformed into infective metacyclic trypomastigotes and released in the feces. The most effective vector species tend to defecate on the host, either during or after feeding, facilitating parasite transmission through mucous membranes or breaks in the skin. Scratching can help inoculate them into the bite wound. Humans and animals can also be infected by eating triatomine insects or insect feces. Human outbreaks have been linked to triatomine-contaminated fruits, vegetables and unpasteurized fruit juices. Experiments suggest that infectious T. cruzi can persist for more than 24-72 hours in some juices held at room temperature, and longer when they are refrigerated. sometimes Contamination from the anal gland secretions of opossums, which can contain infectious T. cruzi, was thought to be involved in at least one outbreak involving vegetables. Undercooked meat or other animal tissues, especially game meat from reservoir hosts, has been implicated uncommonly in human cases, and could also be an important source for some animals.

T. cruzi is not contagious by casual contact; however, it can be transmitted in blood transfusions and transplanted organs. Transplacental transmission can occur in humans. It has also been documented in some other species, including dogs and bats. *T. cruzi* may be present occasionally in milk, but transmission to human infants by breast-feeding seems to be very rare. However, the risk may be higher when the milk is contaminated by blood, or at times when the parasite levels are higher, particularly the early stages of the infection. Sexual transmission has been demonstrated in acutely and chronically infected mice in the laboratory, but its significance in other species (if any) is still uncertain.

Laboratory infections usually occur when the parasites contact mucous membranes or broken skin, or are accidentally injected via needlestick injuries, but aerosol transmission might be possible in this setting.

Disinfection

T. cruzi, an obligate intracellular parasite, can be destroyed by several hours of exposure to direct sunlight and drying, or other harsh environments. This organism is also susceptible to many disinfectants including 1% sodium hypochlorite, 70% ethanol, iodine/alcohol solutions, glutaraldehyde and formaldehyde. It can be inactivated by standard heat sterilization methods: moist heat (121°C/250°F for a minimum of 15 minutes) or dry heat (160 to 170°C/320-338°F for at least one hour).

Infections in Animals

Incubation Period

Experimentally infected dogs may develop acute clinical signs several days to several weeks after inoculation; however, dogs can also remain asymptomatic for a prolonged period before developing heart disease. In some naturally infected dogs, this seems to take years.

Clinical Signs

Dogs

Most of the information about Chagas disease in dogs comes from experimentally infected animals. Dogs that become ill shortly after inoculation are reported to have a fever and nonspecific signs of illness (e.g., anorexia, lethargy, an unkempt hair coat, lymphadenopathy), and, in some cases, additional signs including enlargement of the liver and/or spleen, diarrhea, ascites and palpebral edema. Some dogs can develop acute myocarditis at this stage, sometimes resulting in arrhythmias or sudden collapse and death. A few animals inoculated with a South American strain of T. cruzi had a localized painless induration, called a chagoma, where the parasite entered the skin; however, chagomas have rarely been documented in other dogs. After the acute phase, experimentally infected dogs become asymptomatic for a prolonged period, but some animals eventually develop congestive heart failure. Right-sided heart failure is usually seen initially, but progresses to chronic myocarditis with cardiac dilatation and arrhythmias.

Limited information is available from naturally infected dogs. In one large retrospective study from Texas, heart disease was the most common syndrome in both puppies and adults. Sudden death was the most common presentation; other common findings included various signs that can be associated with heart disease, such as ascites, an enlarged heart, cardiac conduction disturbances, lethargy and respiratory difficulties. Hepatomegaly, anemia, diarrhea, vomiting and edema were reported less often. In another report, a few congenitally infected puppies had a persistent fever, weight loss, chronic diarrhea and signs of heart disease.

Atypical cases have also been reported in dogs. One infected dog had a fever, anorexia, lethargy, weight loss, generalized lymphadenopathy and dependent, pitting edema, without cardiac signs or lesions. Neurological signs such as lameness or coma have been reported occasionally. A case of Chagas disease in a 13-month-old Doberman pinscher presented as slowly progressive paraparesis with temporal, supraspinatus and infraspinatus muscle atrophy, bilateral enophthalmos, superficial inguinal lymphadenopathy, tachycardia with pulse deficits, and chorioretinitis. In addition to neurological abnormalities in the hindlegs and forelegs, this dog had cranial nerve deficits and a delayed gag reflex.

Experimentally infected dogs can develop histological abnormalities in the esophagus and stomach, but unlike humans, megaesophagus and megacolon have not been reported in this species.

Nonhuman primates

Captive nonhuman primates usually have few or no signs during the acute stage of the disease, but they can develop irreversible myocarditis and dilated

cardiomyopathy during the chronic stage. Subclinical conduction and echocardiographic abnormalities may be seen before heart disease becomes apparent. Megaesophagus and encephalitis have also been reported in nonhuman primates.

Other species

Information about Chagas disease in other species is limited. Symptomatic Chagas disease has been rarely described in cats. The clinical signs in reported cases from South America include fever, edema, weight loss and neurological signs such as convulsions and paresis. An infected horse in the U.S., which had parasites in a spinal lesion, had a 6-month history of hindlimb lameness and ataxia. Experimentally infected pigs did not develop acute clinical signs and had minimal tissue lesions.

Mild, histologically evident myocarditis, without obvious clinical signs, was reported in some infected wild raccoons and opossums. Naturally infected rats can develop arrhythmias and more severe cardiac lesions. The death of one captive hedgehog was also attributed to Chagas disease. Infertility, fetal losses, reduced birth weights and early postnatal deaths were reported in some pregnant mice.

Post Mortem Lesions di Click to view images

In dogs, acute disease is characterized mainly by cardiac lesions, which are particularly prominent on the right side. The myocardium may be pale, and subendocardial and subepicardial hemorrhages are often present. There may also be multiple yellowish-white spots and streaks, mainly involving the coronary groove. Pericardial effusion has been reported in some naturally infected dogs. Additional lesions may include secondary pulmonary edema, congestion in the liver, spleen and kidneys, and a modified transudate in the peritoneal cavity. Gross lesions may be absent in some acute cases. In most dogs with chronic Chagas disease, the heart is bilaterally enlarged and flaccid, with thinning of areas in the ventricular walls. In some atypical cases, however, the heart did not have gross lesions.

Microscopic and/or gross cardiac lesions of varying severity (myocarditis, epicarditis) have usually been the most prominent lesions in other animals, including nonhuman primates, wild raccoons and opossums. However, the heart and other internal organs were unaffected in a horse with neurological signs. In this animal, the lesions were limited to focal congestion and hemorrhage in a segment of the spinal cord where trypanosomes were detected on histopathology.

Diagnostic Tests

T. cruzi or its nucleic acids may be found in the blood or myocardium, and sometimes in other organs and tissues (e.g., lymph nodes, liver, gastrointestinal tract, cerebrospinal fluid). Direct detection of the organism is more likely to be successful in the acute stage of the

infection. Organisms may sometimes be observed by light microscopy in a stained smear or tissues, but must be distinguished from other pathogenic and nonpathogenic trypanosomes (e.g., T. rangeli) by additional testing. Culture of T. cruzi may take 1-6 months, and requires highly trained personnel. This organism can be isolated in various specialized media including liver infusion tryptose medium or Novy-MacNeal-Nicolle medium, as well as Vero cell lines. Xenodiagnosis is considered to be one of the most accurate tests for Chagas disease in South America, but it is not usually available in other regions. In xenodiagnosis, laboratory-reared, T. cruzi-free triatomine insects are allowed to feed on an infected individual: the parasites may be found in the intestinal contents of the insect 1-2 months later. Animal inoculation (guinea pig, mouse or rat) has also been used to isolate T. cruzi, though mainly in the past. Some laboratories may have PCR tests that can detect T. cruzi DNA directly in clinical samples.

Various serological tests, including indirect immunofluorescence (IFA), direct and indirect hemagglutination, complement fixation, ELISAs, radioimmunoprecipitation and other assays, can detect antibodies to *T. cruzi*. Some of these tests were originally developed for humans, but have been used in dogs and other animals. IFA is used most often in dogs. There are no validated serological tests for some species. Some tests may be complicated by cross-reactions with other parasites, particularly *Leishmania*. The presence of antibodies alone does not prove that an illness is caused by *T. cruzi*, as some infected animals are asymptomatic. However, a high titer, combined with characteristic clinical signs, is one criterion that has been used to diagnose Chagas disease in dogs.

Treatment

Dogs have occasionally been treated with anti-parasitic drugs. Benznidazole and nifurtimox, the two drugs used to treat Chagas disease in Latin America, are not widely available outside this area. These drugs are more likely to be effective in the early stages; by the time of diagnosis, treatment may be too late to prevent the progression of the disease. In one recent study, treatment of experimentally infected dogs with benznidazole during the chronic stage did not prevent increases in the size of the heart chambers, compared to untreated dogs, although cardiac function was slightly better.

Control

Disease reporting

Veterinarians who encounter or suspect Chagas disease should follow their national and/or local guidelines for disease reporting. This disease is reportable in some U.S. states, but not others.

Prevention

Preventive measures mainly depend on reducing exposure to triatomine insects and preventing the ingestion

of infected raw tissues, especially tissues from potentially infected wild animals. Strict indoor housing in wellconstructed homes or other facilities is likely to reduce exposure to infected insects. Housing animals indoors at night, when most triatomine insects are active, may also be helpful. Some triatomines have been found to colonize kennels in the U.S., contributing to cases of Chagas disease in dogs. Infected insects have also been found at some primate facilities. Residual insecticides may decrease the number of insect vectors in these situations, and netting or mesh barriers to exclude bugs may also be helpful. In breeding kennels, testing bitches for *T. cruzi*-might decrease the incidence of Chagas disease. However, all dogs do not seem to pass the parasite to their offspring.

Morbidity and Mortality

Infection with *T. cruzi* can be common among wildlife and domestic animals in endemic areas, but the prevalence varies with the region and species. Surveys in South America and the Caribbean have reported seroprevalence rates ranging from 4% to > 60% in dogs, and from 2% to 79% in cats. Approximately 1% to 22% of dogs in various southern U.S. states also have antibodies to this organism. In the U.S., the infection rate is highest among dogs in rural locations, and in dogs that are regularly exposed to wildlife (e.g., hunting dogs) and/ or insect vectors. Up to 50-60% of kenneled hunting dogs and dogs in triatomine infested indoor-outdoor kennels were seropositive in two studies.

In some parts of the U.S., practitioners may regularly see clinical cases in dogs. One study documented more than 500 cases over a period of 15 years. Low levels of local transmission have also been reported in some U.S. captive primate colonies. There is little information about other domestic animal hosts, including cats. A clinical case in one horse in the U.S., and a report of antibodies in 40% of horses tested, suggest that some cases in this species might be missed.

There is little information on the morbidity and mortality rates in dogs, except in experimentally infected animals, where large numbers of parasites may be administered, and 50% or more of the animals may die during the acute stage. Based on human data, some sources suggest that approximately 5% of naturally infected dogs would be expected to become symptomatic during the acute stage. After the diagnosis of chronic cardiac disease, naturally infected dogs survived for 0 months to 5 years.

Whether immunosuppression ever plays a role in the severity or onset of clinical signs in animals is generally unknown. However, apparent reactivation of *T. cruzi* infection occurred in two rhesus macaques (*Macaca mulatta*) coinfected with an immunosuppressive virus (simian immunodeficiency virus).

Infections in Humans

Incubation Period

In people who develop symptoms in the early stages of infection (acute Chagas disease), the incubation period is usually 5-14 days after exposure via triatomine bites, and it can be 3-30 days in foodborne outbreaks. Infections acquired in a blood transfusion seem to become apparent somewhat later, with incubation periods ranging from 20 days to 3 months. Many people have no symptoms until the chronic stage, which can occur years or decades after they were infected.

Clinical Signs

The acute phase is defined as the period during which parasites can be found easily in the blood. This stage often passes without any clinical signs except in foodborne outbreaks, where the dose of the organism is likely to be higher, or in more vulnerable populations such as young children. The symptoms of the acute phase are highly variable, and may include fever, headache, anorexia, malaise, myalgia, joint pain, weakness, nausea, vomiting, diarrhea, hepatomegaly, splenomegaly, and generalized or localized lymphadenopathy. Some patients may develop edema, either generalized or localized to the face and/or lower extremities. Epigastric pain, jaundice, hematemesis, hematochezia, melena, epistaxis and cough have also been reported, especially in foodborne cases. Lesions sometimes occur at the site of parasite entry: there may be a chagoma (a localized painless, erythematous induration) on the skin, or painless edema of one (or occasionally both) eyes, often accompanied by conjunctivitis and enlargement of the local lymph nodes. The latter syndrome, called Romaña's sign, occurs after entry via the conjunctiva, and usually persists for 1 to 2 months. Patients occasionally develop a diffuse morbilliform rash, but this usually disappears within several days. Serious complications during the acute phase can include subclinical or clinical myocarditis, with signs ranging from ECG abnormalities and arrhythmias to death, as well as meningoencephalitis. These serious syndromes tend to be uncommon, but have been reported more often in foodborne outbreaks. In most cases, the clinical signs of acute Chagas disease resolve within weeks to months without treatment: however, some acute cases can be fatal.

After the acute stage, parasites disappear from the blood, and infected people become asymptomatic for a prolonged or indefinite period. The period between the acute stage and the onset of chronic clinical signs is sometimes called the indeterminate phase; others consider it to be part of the chronic stage. In some cases, a mild sensory-motor peripheral neuropathy has been found during the indeterminate as well as the chronic stage.

Years after they were infected, some people develop signs of organ failure, usually involving the heart, and/or the digestive system. Signs of cardiac involvement can include arrhythmias and conduction abnormalities, heart

failure, apical aneurisms, embolic signs including stroke or pulmonary embolism, and sudden death. Left ventricular dilation and dysfunction may be apparent initially, but biventricular congestive heart failure is common in the later stages. Some patients have chest pains without evidence of coronary artery disease. The most common gross abnormalities in the digestive tract are megaesophagus and megacolon. The symptoms of megaesophagus may include pain during swallowing, excessive salivation, regurgitation and chest pain. Dysphagia mainly occurs with dry, solid and cold food. Aspiration pneumonitis and esophageal rupture are possible complications, and there is an increased risk for cancer of the esophagus. Megacolon results in severe constipation, which can last for a few days to months. There may also be abdominal pain, often associated with episodes of constipation, and asymmetric distention of the abdomen. Potential complications of megacolon include intestinal occlusion, volvulus, fecalomas, ulceration or intestinal perforation with peritonitis. Patients with Chagas disease may also develop abnormalities (mega-gallbladder gall bladder or cholelithiasis), and they have an increased chance of developing gastric ulcers or chronic gastritis. Small intestinal dilatation is rare.

Infected women can give birth to congenitally infected infants, whether or not they have clinical signs at the time of the pregnancy. Many or most of these infants are asymptomatic at birth, but a few are born with clinical signs. Others can become ill over the next few weeks or months, or develop chronic Chagas disease later in life. The most common symptoms in infants are premature birth, low birth weight, hepatosplenomegaly, jaundice, anemia and thrombocytopenia. Respiratory distress syndrome. meningoencephalitis and/or signs of acute myocarditis/ cardiac insufficiency can be seen in severe cases. Uncommonly reported conditions include megaesophagus and megacolon, which may even be present at birth, and ocular disease with chorioretinitis and opacification of the vitreous body. Transplacental infections are also suggested to cause some abortions, but this remains to be proven.

Immunosuppressed individuals are at risk for reactivation of T. cruzi replication. While reactivation may be subclinical, it can also result in the reappearance of acute stage symptoms including nonspecific signs (e.g., malaise, weight loss, hepatosplenomegaly), cardiac complications, meningoencephalitis, or other syndromes such as fever and skin lesions, especially erythematous nodules or plaques. Cardiac involvement can appear as acute myocarditis, but it may also present as an accelerated progression of existing chronic Chagas heart disease. In transplant patients, the signs of reactivation can be mistaken for rejection of the organ. Both encephalitis and brain masses caused by T. cruzi are both common in HIV infected people with low CD4 counts. These mass lesions is not usually seen in immunocompetent people or in patients with other immunosuppressive conditions, although encephalitis is

possible. Other complications, including parasite invasion of the gastrointestinal tract and peritoneum have been reported.

Diagnostic Tests

Light microscopy can sometimes detect T. cruzi in stained samples of blood, cerebrospinal fluid or tissues (e.g., heart, chagomas) during the acute stage or in reactivated infections. Concentration techniques, such as examination of the buffy coat, increase the probability of finding the parasites in blood. In immunocompromised patients, parasites may also be present in various atypical sites, including skin lesions. PCR can be used for diagnosis during the acute stage and in congenitally infected infants. Quantitative (real time) PCR may demonstrate rising levels of nucleic acids when parasites are reactivated in chronically infected, immunosuppressed individuals. T. cruzi can also be identified by xenodiagnosis, cultured from blood samples or tissues, or isolated by animal inoculation. However, these isolation methods are generally used only to confirm a diagnosis if other tests are inconclusive, in research, or to isolate strains of parasites.

Serology is most often used to diagnose chronic infections, or to identify congenitally infected infants after maternal antibodies decline. The World Health Organization currently recommends the use of two serological tests based on two different antigens. Commonly used assays include IFA, hemagglutination and immunoassays such as ELISAs. Other tests such as radioimmunoprecipitation or trypomastigote excretedsecreted antigen immunoblot (TESA-blot) may be employed, often as confirmatory tests, in some areas. Serology is sometimes negative or inconclusive in people who are immunosuppressed.

Treatment

People with acute or reactivated infections, and congenitally infected infants, are treated with the antiparasitic drugs benznidazole or nifurtimox. In reactivated infections, this treats the clinical signs but does not eliminate the parasite from the body. Outside Latin America, these drugs may be available only through special programs and government sources (e.g., as an investigational new drug from the CDC Drug Service in the U.S.). They must be given for prolonged periods, and can have significant side effects. New drugs and new combination treatments with other drugs are being researched.

Treatment early in the infection can prevent the development of chronic complications. After this stage, antiparasitic drugs become less effective, and drug treatment recommendations may vary with the age of the patient and other factors. For instance, children seem to respond well, and they are treated whether the infection is acute or chronic. Chronic cardiac disease is treated similarly to heart conditions from other causes. A pacemaker may be necessary, and a heart transplant can be considered. Surgery, balloon dilation of the gastroesophageal junction and/or symptomatic relief may be used for chagasic megaesophagus or megacolon.

Prevention

Prevention relies on preventing bites or food contamination from triatomine insects, congenital transmission, and person-to-person transmission in blood transfusions or organ transplants.

Most species of triatomine insects, including all species involved in domestic cycles, usually feed at night and withdraw to their hiding places in daylight. Sleeping in poorly constructed houses should, if possible, be avoided. Houses can be improved by plastering walls, improving flooring and taking other measures to remove the cracks where these insects hide, and using screens and other barriers to exclude peridomestic and sylvatic triatomines. Animal pens and storage areas and wild animal nests, which may contain triatomines, should be kept at a distance from the home. Where triatomine insects may be present, sleeping under an insecticide-impregnated bed net can be helpful. Bed nets should be tucked tightly under the mattress before dusk.

Regular spraving of insecticides in and around houses can reduce the number of insects, and in some cases, eliminate them. Vector control programs to eliminate domestic populations of T. infestans and other important triatomines are being conducted in a number of areas in South and Central America. Triatomine species that occur in sylvatic cycles, but opportunistically colonize human dwellings, can also be controlled or eliminated within the home; however, they may recolonize. Where these bugs enter homes only occasionally, such as in some parts of the U.S., frequent inspection of hiding places (e.g., between mattresses, under bedding, in pet beds), may be effective. Measures to reduce the attraction of sylvatic triatomines to houses include minimizing outdoor lighting, changing white outdoor lights to yellow bulbs, and closing blinds/ curtains when indoor lights are on. Thick clothing, including shoes and socks, may help prevent bites outdoors. Preliminary work suggests that citronella may be an effective repellant.

Preventive measures for foodborne Chagas disease include thoroughly washing vegetables, practicing good hygiene (e.g., washing the hands before food preparation or eating) and protecting all foods from contamination by insects or their feces. Foods that might be contaminated, including meats, should be cooked to $> 45^{\circ}C$ (113°F) or pasteurized.

Pregnant women can be tested for Chagas disease, and their infants monitored and treated if necessary. Some recent evidence suggests that antiparasitic treatment of women before a pregnancy may significantly reduce the risk of transmission, although infected women may not themselves be cured. Blood supplies can be protected by screening donors. The risk of infection can be decreased, but not eliminated, by leucocyte depletion, irradiation or

freezing. Some countries do not allow high risk donors to donate blood. Heart or intestinal transplants from infected people are contraindicated, but policies on the transplantation of other organs vary. A limited number of studies suggest that *T. cruzi* is transmitted in < 35% of kidney or liver transplants, and post-transplant monitoring and treatment can minimize the risk.

People who handle potentially infected live animals, carcasses, tissues or *T. cruzi* cultures (e.g., veterinarians, hunters, laboratory workers) should protect their skin and mucous membranes from contamination with parasites in blood or tissues. If an accidental exposure occurs, the site should be disinfected immediately.

Morbidity and Mortality

Risk factors for Chagas disease include living in substandard housing and/or participating in activities that increase contact with triatomine vectors or the tissues of infected animals. People who spend significant amounts of time outdoors in triatomine habitats (e.g., piassava gatherers in the Amazon) are among those at risk. In some areas, outbreaks have been linked to foods such as fresh fruit juices, vegetables and even water contaminated by sylvatic triatomines. Reports of such outbreaks seem to be increasing, especially where vectors have been controlled inside homes. Occasional cases have also been associated with undercooked meat, especially game meat.

In endemic areas, many people become infected with *T. cruzi* in childhood. Congenital infections occur in both endemic and non-endemic regions. Approximately half of mothers first infected during the pregnancy, and 5% of chronically infected women, are thought to transmit *T. cruzi* to their infants. The latter rate may differ between regions, with reported transmission rates ranging from 1% to 10%. Transmission also seems to be more common if the mother is coinfected with HIV. All infants born to an infected mother are not necessarily infected.

In South and Central America, campaigns to control domestic cycle vectors have significantly decreased the number of new human infections, but Chagas disease is still a widespread problem. Most cases of Chagas disease outside Latin America occur in immigrants and travelers. The number of infected people, and the risk of transmission to blood transfusion recipients and infants, have become significant concerns in the U.S., Europe and other areas. Infections acquired locally from triatomines seem to be uncommon in the U.S., with < 50 cases documented as of 2017; nevertheless, small numbers of cases have been identified regularly in recent years.

The morbidity and mortality rates vary with the stage of the disease and syndrome. Approximately 5% of people infected with *T. cruzi* via insect bites are thought to develop acute symptoms, and < 1% of these cases are severe overall. Severe cases and deaths are more common in young children, the elderly and people who are immunocompromised. Higher morbidity and mortality rates have been reported among healthy people after foodborne transmission: in outbreaks affecting 10 people or more, 0% to 33% of the infected people died. Neurological involvement can have a high case fatality rate, especially in severely immunosuppressed patients.

An estimated 20-30% of humans infected with *T. cruzi* eventually develop chronic disease, with some estimates ranging from 10% to 50%. Why this infection progresses to chronic organ involvement in some patients, but not others, is not known. Cardiac disease occurs throughout the regions where Chagas disease is endemic, but digestive abnormalities seem to be rare in some areas. Cardiac involvement is eventually fatal in many chronic cases. Occasionally, deaths are also caused by other chronic complications, such as volvulus of a dilated megacolon.

Internet Resources

Centers for Disease Control and Prevention (CDC), U.S. <u>http://www.cdc.gov/chagas/</u>

Global Chagas Disease Coalition http://www.coalicionchagas.org/en/

International Federation of Associations of People Affected by Chagas Disease (FINDECHAGAS) http://www.findechagas.com/

Southern Cone Initiative to Control/Eliminate Chagas Disease (INCOSUR) http://www.paho.org/hq/index.php?option=com_content&v iew=article&id=6001%3A2011-iniciativa-cono-surcontrolar-eliminar-enfermedad-chagasincosur&catid=4059%3Achagas-subregionals-initiativesindex&Itemid=4219&lang=en

The Merck Manual http://www.merckmanuals.com/professional

The Merck Veterinary Manual http://www.merckvetmanual.com

World Health Organization. Chagas Disease <u>http://www.who.int/chagas/en/</u>

Acknowledgements

This factsheet was written by Anna Rovid Spickler, DVM, PhD, Veterinary Specialist from the Center for Food Security and Public Health. The U.S. Department of Agriculture Animal and Plant Health Inspection Service (USDA APHIS) provided funding for this factsheet through a series of cooperative agreements related to the development of resources for initial accreditation training.

The following format can be used to cite this factsheet. Spickler AR. 2017. *American Trypanosomiasis (Chagas Disease)*. Retrieved from http://www.cfsph.iastate.edu/DiseaseInfo/factsheets.php.

References

- Acha PN, Szyfres B [Pan American Health Organization (PAHO)].
 Zoonoses and communicable diseases common to man and animals. Volume 3. Parasitoses. 3rd ed. Washington DC: PAHO; 2003. Scientific and Technical Publication No. 580. Chagas disease; p. 23 -34.
- Angheben A, Boix L, Buonfrate D, Gobbi F, Bisoffi Z, Pupella S, Gandini G, Aprili G. Chagas disease and transfusion medicine: a perspective from non-endemic countries. Blood Transfus. 2015;13(4):540-50.
- Apt W, Arribada A, Zulantay I, Saavedra M, Muñoz C, Toro B, Vega B, Rodríguez J. Chronic Chagas cardiopathy in Chile. Importance of *Trypanosoma cruzi* burden and clinical evaluation. Acta Trop. 2016;162:155-66.
- Arganaraz ER, Hubbard GB, Ramos LA, Ford AL, Nitz N, Leland MM, Vandeberg JL, Teixeira AR. Blood-sucking lice may disseminate *Trypanosoma cruzi* infection in baboons. Rev Inst Med Trop Sao Paulo. 2001;43:271-6.
- Bahia M, de Nazaré Leite Barros F, Magalhães-Matos PC, de Souza Gonçalves T, Chiesorin Neto L, Oliveira Faria DC, Aparecida Romeiro S, Barros Monteiro FO(4,), Góes-Cavalcante G, Scofield A. *Trypanosoma cruzi* infection in captive neotropical primates in the Brazilian Amazon. Am J Primatol. 2017;79(2):1-6.
- Balan LU, Yerbes IM, Piña MA, Balmes J, Pascual A, Hernández O, Lopez R, Monteón V. Higher seroprevalence of *Trypanosoma cruzi* infection in dogs than in humans in an urban area of Campeche, Mexico. Vector Borne Zoonotic Dis. 2011;11:843-4.
- Barbosa RL, Dias VL, Pereira KS, Schmidt FL, Franco RM, Guaraldo AM, Alves DP, Passos LA. Survival *in vitro* and virulence of *Trypanosoma cruzi* in açaí pulp in experimental acute Chagas disease.Food Prot. 2012;75(3):601-6.
- Barr SC. American trypanosomiasis in dogs. Compend Contin Educ Vet Pract 1991;13:745-54.
- Barr, SC, Brown CC, Dennis VA, Klei TR. Infections of inbred mice with three *Trypanosoma cruzi* isolates from Louisiana mammals. J Parasitol. 1990;76(6):918-21.
- Barr SC, Brown CC, Dennis VA, Klei TR. The lesions and prevalence of *Trypanosoma cruzi* in opossums and armadillos from southern Louisiana. J Parasitol. 1991;77(4):624-7.
- Barr SC, Gossett KA, Klei TR. Clinical, clinicopathologic, and parasitologic observations of trypanosomiasis in dogs infected with North American *Trypanosoma cruzi* isolates. Am J Vet Res. 1991;52(6):954-60.
- Barr SC, Van Beek O, Carlisle-Nowak MS, Lopez JW, Kirchhoff LV, Allison N, Zajac A, de Lahunta A, Schlafer DH, Crandall WT. *Trypanosoma cruzi* infection in Walker hounds from Virginia. Am J Vet Res. 1995;56(8):1037-44.
- Beard CB, Pye G, Steurer FJ, Rodriguez R, Campman R, Peterson AT, Ramsey J, Wirtz RA, Robinson LE. Chagas disease in a domestic transmission cycle, southern Texas. USA. Emerg Infect Dis. 2003;9(1):103-5.
- Beaver PC, Jung RC, Cupp EW. Clinical parasitology. 9th ed. Philadelphia: Lea & Febiger; 1984. *Trypanosoma cruzi*; p. 88-96.

- Benjamin RJ, Stramer SL, Leiby DA, Dodd RY, Fearon M, Castro E. *Trypanosoma cruzi* infection in North America and Spain: evidence in support of transfusion transmission. Transfusion. 2012;52(9):1913-21
- Bern C. Chagas disease in the immunosuppressed host. Curr Opin Infect Dis. 2012;25(4):450-7.
- Bern C, Martin DL, Gilman RH. Acute and congenital Chagas disease. Adv Parasitol. 2011;75:19-47.
- Bern C, Kjos S, Yabsley MJ, Montgomery SP. *Trypanosoma cruzi* and Chagas' disease in the United States. Clin Microbiol Rev. 2011;24(4):655-81.
- Blum JA, Zellweger MJ, Burri C, Hatz C. Cardiac involvement in African and American trypanosomiasis. Lancet Infect Dis. 2008;8(10):631-41.
- Bonfante-Cabarcas R, Rodríguez-Bonfante C, Vielma BO, García D, Saldivia AM, Aldana E, Curvelo JL. Seroprevalence for *Trypanosoma cruzi* infection and associated factors in an endemic area of Venezuela. Cad Saude Publica. 2011;27:1917-29.
- Bradley, KK Bergman DK, Woods JP, Crutcher JM, Kirchhoff LV. Prevalence of American trypanosomiasis (Chagas disease) among dogs in Oklahoma. J Am Vet Med Assoc. 2000;217(12):1853-7.
- Braund KG, editor. Clinical neurology in small animals localization, diagnosis and treatment. Ithaca, NY: International Veterinary Information Service (IVIS); 2003 Feb. Inflammatory diseases of the central nervous system. Available at: http://www.ivis.org/special_books/Braund/braund27/ivis.pdf.* Accessed 2 Feb 2006.
- Bryan LK, Hamer SA, Shaw S, Curtis-Robles R, Auckland LD, Hodo CL, Chaffin K, Rech RR. Chagas disease in a Texan horse with neurologic deficits. Vet Parasitol. 2016;216:13-7.
- Cantillo-Barraza O, Chaverra D, Marcet P, Arboleda-Sánchez S, Triana-Chávez O. *Trypanosoma cruzi* transmission in a Colombian Caribbean region suggests that secondary vectors play an important epidemiological role. Parasit Vectors. 2014 Aug 20;7:381.
- Cardinal MV, Castanera MB, Lauricella MA, Cecere MC, Ceballos LA, Vazquez-Prokopec GM, Kitron U, Gurtler RE. A prospective study of the effects of sustained vector surveillance following community-wide insecticide application on *Trypanosoma cruzi* infection of dogs and cats in rural Northwestern Argentina. Am J Trop Med Hyg. 2006;75:753-61.
- Cardinal MV, Lauricella MA, Marcet PL, Orozco MM, Kitron U, Gurtler RE. Impact of community-based vector control on house infestation and *Trypanosoma cruzi* infection in *Triatoma infestans*, dogs and cats in the Argentine Chaco. Acta Trop. 2007;103:201-11.
- Carlier Y, Sosa-Estani S, Luquetti AO, Buekens P. Congenital Chagas disease: an update. Mem Inst Oswaldo Cruz. 2015;110(3):363-8.
- Carod-Artal FJ. American trypanosomiasis. Handb Clin Neurol. 2013;114:103-23.
- Cevallos AM, Hernández R. Chagas' disease: pregnancy and congenital transmission. Biomed Res Int. 2014;2014:401864.

Chikweto A, Kumthekar S, Chawla P, Tiwari KP, Perea LM, Paterson T, Sharma RN. Seroprevalence of *Trypanosoma cruzi* in stray and pet dogs in Grenada, West Indies. Trop Biomed. 2014;31(2):347-50.

Cicora F, Escurra V, Bibolini J, Petroni J, González I, Roberti J. Cerebral trypanosomiasis in a renal transplant recipient. Transpl Infect Dis. 2014;16(5):813-7.

Corti M. AIDS and Chagas' disease. AIDS Patient Care STDS. 2000;14(11):581-8.

Coura JR. Chagas disease: control, elimination and eradication. Is it possible? Mem Inst Oswaldo Cruz. 2013;108(8):962-7.

Coura JR, Dias JC. Epidemiology, control and surveillance of Chagas disease--100 years after its discovery. Mem Inst Oswaldo Cruz. 2009;104(4):31-40.

Coura JR, Junqueira AC. Ecological diversity of *Trypanosoma cruzi* transmission in the Amazon basin. The main scenaries in the Brazilian Amazon. Acta Trop. 2015;151:51-7.

Coura JR, Viñas PA, Junqueira AC. Ecoepidemiology, short history and control of Chagas disease in the endemic countries and the new challenge for non-endemic countries. Mem Inst Oswaldo Cruz. 2014;109(7):856-62.

Crisante G, Rojas A, Teixeira MM, Añez N. Infected dogs as a risk factor in the transmission of human *Trypanosoma cruzi* infection in western Venezuela. Acta Trop. 2006;98:247-54.

Cruz-Chan JV, Bolio-González M, Colín-Flores R, Ramirez-Sierra MJ, Quijano-Hernandez I, Dumonteil E. Immunopathology of natural infection with *Trypanosoma cruzi* in dogs.Vet Parasitol. 2009 ;162(1-2):151-5.

Curtis-Robles R, Snowden KF, Dominguez B, Dinges L, Rodgers S, Mays G, Hamer SA. Epidemiology and molecular typing of *Trypanosoma cruzi* in naturally-infected hound dogs and associated triatomine vectors in Texas, USA. PLoS Negl Trop Dis. 2017;11(1):e0005298.

Curtis-Robles R, Zecca IB, Roman-Cruz V, Carbajal ES, Auckland LD, Flores I, Millard AV, Hamer SA. *Trypanosoma cruzi* (agent of Chagas disease) in sympatric human and dog populations in "colonias" of the Lower Rio Grande Valley of Texas. Am J Trop Med Hyg. 2017 [Epub ahead of print].

Delgado MA, Santos-Buch CA. Transplacental transmission and fetal parasitosis of *Trypanosoma cruzi* in outbred white Swiss mice. Am J Trop Med Hyg. 1978;27(6):1108-15.

de Lima JS, Rocha FL, Alves FM, Lorosa ES, Jansen AM, de Miranda Mourão G. Infestation of arboreal nests of coatis by triatomine species, vectors of *Trypanosoma cruzi*, in a large neotropical wetland.bJ Vector Ecol. 2015;40(2):379-85.

Devera R, Fernandes O, Coura JR. Should *Trypanosoma cruzi* be called "cruzi" complex? A review of the parasite diversity and the potential of selecting population after *in vitro* culturing and mice infection. Mem Inst Oswaldo Cruz. 2003;98(1):1-12.

Dias JC. Elimination of Chagas disease transmission: perspectives. Mem Inst Oswaldo Cruz. 2009;104(4):41-5.

Dickerson MF, Astorga NG, Astorga NR, Lewis AD. Chagas disease in 2 geriatric rhesus macaques (*Macaca mulatta*) housed in the Pacific Northwest. Comp Med. 2014;64(4):323-8.

Dorn PL, Daigle ME, Combe CL, Tate AH, Stevens L, Phillippi-Falkenstein KM. Low prevalence of Chagas parasite infection in a nonhuman primate colony in Louisiana. J Am Assoc Lab Anim Sci. 2012;51(4):443-7. Enriquez GF, Cardinal MV, Orozco MM, Schijman AG, Gürtler RE. Detection of *Trypanosoma cruzi* infection in naturally infected dogs and cats using serological, parasitological and molecular methods. Acta Trop. 2013;126(3):211-7.

Filigheddu MT, Górgolas M, Ramos JM. Orally-transmitted Chagas disease. Med Clin (Barc). 2017;148(3):125-31.

Fortes-Rêgo J. [Acute atypical polyneuropathy in chronic Chagas' disease: report of a case]. Arq Neuropsiquiatr. 1984;42(1):77-81.

Galvão C, Justi SA. An overview on the ecology of *Triatominae* (Hemiptera:Reduviidae). Acta Trop. 2015;151:116-25.

Garcia S, Ramos CO, Senra JF, Vilas-Boas F, Rodrigues MM, Campos-de-Carvalho AC, Ribeiro-Dos-Santos R, Soares MB. Treatment with benznidazole during the chronic phase of experimental Chagas' disease decreases cardiac alterations. Antimicrob Agents Chemother. 2005;49(4):1521-8.

Gaspar L, Moraes CB, Freitas-Junior LH, Ferrari S, Costantino L, Costi MP, Coron RP, Smith TK, Siqueira-Neto JL, McKerrow JH, Cordeiro-da-Silva A. Current and future chemotherapy for Chagas disease. Curr Med Chem. 2015;22(37):4293-312.

Gates M, Gerhold RW, Wilkes RP, Gulsby WD, Maestas L, Rosypal A, Miller KV, Miller DL. Parasitology, virology, and serology of free-ranging coyotes (*Canis latrans*) from central Georgia, USA. J Wildl Dis. 2014;50(4):896-901.

Gebrekristos HT, Buekens P. Mother-to-child transmission of *Trypanosoma cruzi*. J Pediatric Infect Dis Soc. 2014;3 Suppl 1:S36-40.

Gomez MB, D'Avila GC, Orellana AL, Cortez MR, Rosa AC, Noireau F, Diotaiuti LG. Susceptibility to deltamethrin of wild and domestic populations of *Triatoma infestans* of the Gran Chaco and the Inter-Andean Valleys of Bolivia. Parasit Vectors. 2014;7:497.

González CR, Reyes C, Canals A, Parra A, Muñoz X, Rodríguez K. An entomological and seroepidemiological study of the vectorial-transmission risk of Chagas disease in the coast of northern Chile. Med Vet Entomol. 2015;29(4):387-92.

Guedes PM, Silva GK, Gutierrez FR, Silva JS. Current status of Chagas disease chemotherapy. Expert Rev Anti Infect Ther. 2011;9(5):609-20.

Guhl F, Auderheide A, Ramírez JD. From ancient to contemporary molecular eco-epidemiology of Chagas disease in the Americas. Int J Parasitol. 2014;44:605-12.

Gunter SM , Brown EL, Gorchakov R, Murray KO, Garcia MN. Sylvatic transmission of *Trypanosoma cruzi* among domestic and wildlife reservoirs in Texas, USA: A review of the historical literature. Zoonoses Public Health. 2016 [Epub ahead of print].

Gunter SM, Murray KO, Gorchakov R, Beddard R, Rossmann SN, Montgomery SP, Rivera H, Brown EL, Aguilar D, Widman LE, Garcia MN. Likely autochthonous transmission of *Trypanosoma cruzi* to humans, South Central Texas, USA. Emerg Infect Dis. 2017;23(3):500-3.

Gürtler RE, Cardinal MV. Reservoir host competence and the role of domestic and commensal hosts in the transmission of *Trypanosoma cruzi*. Acta Trop. 2015;151:32-50.

Haberland A, Saravia SG, Wallukat G, Ziebig R, Schimke I. Chronic Chagas disease: from basics to laboratory medicine. Clin Chem Lab Med. 2013;51(2):271-94.

Harris N, Woc-Colburn L, Gunter SM, Gorchakov R, Murray KO, Rossmann S, Garcia MN. Autochthonous Chagas disease in the southern United States: A case report of suspected residential and military exposures. Zoonoses Public Health. 2017 [Epub ahead of print].

Hemmige V, Tanowitz H, Sethi A. *Trypanosoma cruzi* infection: a review with emphasis on cutaneous manifestations. Int J Dermatol. 2012;51(5):501-8.

Hernandez S, Flores CA, Viana GM, Sanchez DR, Traina MI, Meymandi SK. Autochthonous transmission of *Trypanosoma cruzi* in southern California. Open Forum Infect Dis. 2016;3(4):ofw227.

Herrera CP, Licon MH, Nation CS, Jameson SB, Wesson DM. Genotype diversity of *Trypanosoma cruzi* in small rodents and *Triatoma sanguisuga* from a rural area in New Orleans, Louisiana. Parasit Vectors. 2015;8:123.

Herwaldt BL. Laboratory-acquired parasitic infections from accidental exposures. Clin Microbiol Rev. 2001;14(4):659-88.

Holzworth J, editor. Diseases of the cat. Philadelphia: WB Saunders; 1987. Trypanosomiasis; p. 399.

Houk AE, Goodwin DG, Zajac AM, Barr SC, Dubey JP, Lindsay DS. Prevalence of antibodies to *Trypanosoma cruzi*, *Toxoplasma gondii, Encephalitozoon cuniculi, Sarcocystis neurona, Besnoitia darlingi,* and *Neospora caninum* in North American opossums, *Didelphis virginiana*, from southern Louisiana. J Parasitol. 2010;96(6):1119-22.

Howard EJ, Xiong X, Carlier Y, Sosa-Estani S, Buekens P. Frequency of the congenital transmission of *Trypanosoma cruzi*: a systematic review and meta-analysis. BJOG. 2014;121(1):22-33.

Huprikar S, Bosserman E, Patel G, Moore A, Pinney S, Anyanwu A, Neofytos D, Ketterer D, Striker R, Silveira F, Qvarnstrom Y, Steurer F, Herwaldt B, Montgomery S. Donor-derived *Trypanosoma cruzi* infection in solid organ recipients in the United States, 2001-2011. Am J Transplant. 2013;13(9):2418-25.

Jansen AM, Xavier SC, Roque AL. The multiple and complex and changeable scenarios of the *Trypanosoma cruzi* transmission cycle in the sylvatic environment. Acta Trop. 2015;151:1-15.

Jiménez-Coello M, Acosta-Viana KY, Guzman-Marin E, Gomez-Rios A, Ortega-Pacheco A. Epidemiological survey of *Trypanosoma cruzi* infection in domestic owned cats from the tropical southeast of Mexico. Zoonoses Public Health. 2012;59 Suppl 2:102-9.

Jiménez-Coello M, Acosta-Viana KY, Guzman-Marin E, Ortega-Pacheco A. American trypanosomiasis infection in fattening pigs from the south-east of Mexico. Zoonoses Public Health. 2012;59 Suppl 2:166-9.

Jimenez-Coello M, Poot-Cob M, Ortega-Pacheco A, Guzman-Marin E, Ramos-Ligonio A, Sauri-Arceo CH, Acosta-Viana KY. American trypanosomiasis in dogs from an urban and rural area of Yucatan, Mexico. Vector Borne Zoonotic Dis. 2008;8(6):755-61.

Jorg ME, Natula ON. *Cimex lectularius* L. (la chinche comun de cama) trasmisor de *Trypanosoma cruzi*. Prensa Med Argent. 1982;69:528-33.

Jörg ME. Cimex lectularius L. (the common bedbug), the vector of Trypanosoma cruzi. Rev Soc Bras Med Trop. 1992;25:277-8.

Kirchhoff LV. American trypanosomiasis (Chagas' disease). Gastroenterol Clin North Am. 1996;25(3):517-33. Kirchhoff LV. American trypanosomiasis (Chagas' disease)--a tropical disease now in the United States. N Engl J Med. 1993;329(9): 639-44.

Kirchhoff LV. Chagas disease. American trypanosomiasis. Infect Dis Clin North Am. 1993;7(3):487-502.

Kirchhoff LV. Changing epidemiology and approaches to therapy for Chagas disease. Curr Infect Dis Rep 2003; 5:59-65.

Kirchhoff LV, Paredes P, Lomeli-Guerrero A, Paredes-Espinoza M, Ron-Guearror CS, Delgado-Mejia M, Pena-Munoz JG. Transfusion-associated Chagas disease (American trypanosomiasis) in Mexico: implications for transfusion medicine in the United States. Transfusion. 2006;46(2):298-304.

Kirchhoff LV, Votava JR, Ochs DE, Moser DR. Comparison of PCR and microscopic methods for detecting *Trypanosoma cruzi*. J Clin Microbiol. 1996;34(5):1171-5.

Kjos SA, Snowden KF, Craig TM, Lewis B, Ronald N, Olson JK. Distribution and characterization of canine Chagas disease in Texas. Vet Parasitol. 2008;152(3-4):249-56.

Klotz SA, Dorn PL, Mosbacher M, Schmidt JO. Kissing bugs in the United States: risk for vector-borne disease in humans. Environ Health Insights. 2014;8(Suppl 2):49-59.

Klotz SA, Schmidt JO, Dorn PL, Ivanyi C, Sullivan KR, Stevens L. Free-roaming kissing bugs, vectors of Chagas disease, feed often on humans in the Southwest. Am J Med. 2014;127(5):421-6.

Lattes R, Lasala MB. Chagas disease in the immunosuppressed patient. Clin Microbiol Infect. 2014;20(4):300-9.

Leiby DA, Read EJ, Lenes BA, Yund AJ, Stumpf RJ, Kirchhoff LV, Dodd RY. Seroepidemiology of *Trypanosoma cruzi*, etiologic agent of Chagas' disease, in US blood donors. J Infect Dis. 1997;176(4):1047-52.

Leiby DA, Rentas FJ, Nelson KE, Stambolis VA, Ness PM, Parnis C, McAllister HA Jr, Yawn DH, Stumpf RJ, Kirchhoff LV. Evidence of *Trypanosoma cruzi* infection (Chagas' disease) among patients undergoing cardiac surgery. Circulation. 2000 12;102(24):2978-82.

Le Loup G, Pialoux G, Lescure FX. Update in treatment of Chagas disease. Curr Opin Infect Dis. 2011;24(5):428-34.

Lima MM, Sarquis O, de Oliveira TG, Gomes TF, Coutinho C, Daflon-Teixeira NF, Toma HK, Britto C, Teixeira BR, D'Andrea PS, Jansen AM, Bóia MN, Carvalho-Costa FA. Investigation of Chagas disease in four periurban areas in northeastern Brazil: Epidemiologic survey in man, vectors, nonhuman hosts and reservoirs. Trans R Soc Trop Med Hyg. 2012;106:143-9.

López-Cancino SA, Tun-Ku E, De la Cruz-Felix HK, Ibarra-Cerdeña CN, Izeta-Alberdi A, Pech-May A, Mazariegos-Hidalgo CJ, Valdez-Tah A, Ramsey JM. Landscape ecology of *Trypanosoma cruzi* in the southern Yucatan Peninsula. Acta Trop. 2015;151:58-72.

Macedo AM, Oliveira RP, Pena SD. Chagas disease: role of parasite genetic variation in pathogenesis. Expert Rev Mol Med. 2002;4(5):1-16.

Machado EM, Fernandes AJ, Murta SM, Vitor RW, Camilo DJ Jr, Pinheiro SW, Lopes ER, Adad SJ, Romanha AJ, Pinto Dias JC. A study of experimental reinfection by *Trypanosoma cruzi* in dogs. Am J Trop Med Hyg. 2001;65(6):958-65.

Maeda FY, Alves RM, Cortez C, Lima FM, Yoshida N. Characterization of the infective properties of a new genetic group of *Trypanosoma cruzi* associated with bats. Acta Trop. 2011;120(3):231-7.

Malik LH, Singh GD, Amsterdam EA. The epidemiology, clinical manifestations, and management of Chagas heart disease. Clin Cardiol. 2015;38(9):565-9.

Marcili A, Lima L, Valente VC, Valente SA, Batista JS, Junqueira AC, Souza AI, da Rosa JA, Campaner M, Lewis MD, Llewellyn MS, Miles MA, Teixeira MM. Comparative phylogeography of *Trypanosoma cruzi* TCIIc: New hosts, association with terrestrial ecotopes, and spatial clustering. Infect Genet Evol. 2009;9(6):1265-74.

Martin DL, Lowe KR, McNeill T, Thiele EA, Roellig DM, Zajdowicz J, Hunter SA, Brubaker SA. Potential sexual transmission of *Trypanosoma cruzi* in mice. Acta Trop. 2015;149:15-8.

Martinez-Perez A, Norman FF, Monge-Maillo B, Perez-Molina JA, Lopez-Velez R. An approach to the management of *Trypanosoma cruzi* infection (Chagas' disease) in immunocompromised patients. Expert Rev Anti Infect Ther. 2014;12(3):357-73.

Meurs KM, Anthony MA, Slater M, Miller MW. Chronic *Trypanosoma cruzi* infection in dogs: 11 cases (1987-1996). JAVMA 1998;213(4):497-500.

Mjihdi A, Lambot MA, Stewart IJ, Detournay O, Noel JC, Carlier Y, Truyens C. Acute *Trypanosoma cruzi* infection in mouse induces infertility or placental parasite invasion and ischemic necrosis associated with massive fetal loss. Am J Pathol. 2002;161(2):673-80.

Montenegro VM, Jimenez M, Dias JC, Zeledon R. Chagas disease in dogs from endemic areas of Costa Rica. Mem Inst Oswaldo Cruz. 2002;97(4):491-4.

Montgomery SP, Parise ME, Dotson EM, Bialek SR. What do we know about Chagas disease in the United States? Am J Trop Med Hyg. 2016;95(6):1225-7.

Morillo CA, Waskin H, Sosa-Estani S, Del Carmen Bangher M, Cuneo C, et al; STOP-CHAGAS Investigators. Benznidazole and posaconazole in eliminating parasites in asymptomatic *T. cruzi* carriers: The STOP-CHAGAS Trial. J Am Coll Cardiol. 2017;69(8):939-947.

Moscatelli G, Moroni S, García-Bournissen F, Ballering G, Bisio M, Freilij H, Altcheh J. Prevention of congenital Chagas through treatment of girls and women of childbearing age. Mem Inst Oswaldo Cruz. 2015;110(4):507-9.

Mubiru JN, Yang A, Dick EJ Jr, Owston M, Sharp RM, VandeBerg JF, Shade RE, VandeBerg JL. Correlation between presence of *Trypanosoma cruzi* DNA in heart tissue of baboons and cynomolgus monkeys, and lymphocytic myocarditis. Am J Trop Med Hyg. 2014;90(4):627-33.

Murcia L, Simón M, Carrilero B, Roig M, Segovia M. Treatment of infected women of childbearing age prevents congenital *Trypanosoma cruzi* infection by eliminating the parasitemia detected by PCR. J Infect Dis. 2017 [Epub ahead of print].

Nabity MB, Barnhart K, Logan KS, Santos RL, Kessell A, Melmed C, Snowden KF. An atypical case of *Trypanosoma cruzi* infection in a young English Mastiff. Vet Parasitol. 2006;140(3-4):356-61. Ndao M, Kelly N, Normandin D, Maclean JD, Whiteman A, Kokoskin E, Arevalo I, Ward BJ. *Trypanosoma cruzi* infection of squirrel monkeys: comparison of blood smear examination, commercial enzyme-linked immunosorbent assay, and polymerase chain reaction analysis as screening tests for evaluation of monkey-related injuries. Comp Med. 2000;50(6):658-65.

Nieto PD, Boughton R, Dorn PL, Steurer F, Raychaudhuri S, Esfandiari J, Gonçalves E, Diaz J, Malone JB. Comparison of two immunochromatographic assays and the indirect immunoflourescence antibody test for diagnosis of *Trypanosoma cruzi* infection in dogs in south central Louisiana. Vet Parasitol. 2009;165(3-4):241-7.

Norman FF, López-Vélez R. Chagas disease and breast-feeding. Emerg Infect Dis. 2013;19(10):1561-6.

Noya BA, Díaz-Bello Z, Colmenares C, Zavala-Jaspe R, Abate T, Contreras R, Losada S, Artigas D, Mauriello L, Ruiz-Guevara R, Noya O. The performance of laboratory tests in the management of a large outbreak of orally transmitted Chagas disease. Mem Inst Oswaldo Cruz. 2012;107(7):893-8.

Ocaña-Mayorga S, Aguirre-Villacis F, Pinto CM, Vallejo GA, Grijalva MJ. Prevalence, genetic characterization, and 18S small subunit ribosomal RNA diversity of *Trypanosoma rangeli* in triatomine and mammal hosts in endemic areas for Chagas disease in Ecuador. Vector Borne Zoonotic Dis. 2015;15(12):732-42.

Paucar R, Moreno-Viguri E, Pérez-Silanes S. Challenges in Chagas disease drug discovery: A review. Curr Med Chem. 2016;23(28):3154-3170.

Perez CJ, Lymbery AJ, Thompson RC. Reactivation of Chagas disease: Implications for global health. Trends Parasitol. 2015;31(11):595-603.

Perez TD, Figueiredo FB, Junior AA, Silva VL, Madeira MF, Brazil RP, Coura JR. Prevalence of American trypanosomiasis and leishmaniases in domestic dogs in a rural area of the municipality of Sao Joao do Piaui, Piaui state, Brazil. Rev Inst Med Trop Sao Paulo. 2016;58:79.

Pérez-Molina JA, Rodríguez-Guardado A, Soriano A, Pinazo MJ, Carrilero B, García-Rodríguez M, Salas J, Torrús D, Soler-Ferrer C, Puente S, Haro-González JL, Martín-Rabadán P, Gascon J; Chagas Study Group Of The SEMTSI (Sociedad Española de Medicina Tropical Y Salud Internacional [Spanish Society Of Tropical Medicine And International Health]). Guidelines on the treatment of chronic coinfection by *Trypanosoma cruzi* and HIV outside endemic areas. HIV Clin Trials. 2011;12(6):287-98.

Pinto CM, Ocaña-Mayorga S, Tapia EE, Lobos SE, Zurita AP, Aguirre-Villacís F, MacDonald A, Villacís AG, Lima L, Teixeira MM, Grijalva MJ, Perkins SL. Bats, trypanosomes, and triatomines in Ecuador: New insights into the diversity, transmission, and origins of *Trypanosoma cruzi* and Chagas disease. PLoS One. 2015 Oct 14;10(10):e0139999.

Prata A. Clinical and epidemiological aspects of Chagas disease. Lancet Infect Dis. 2001;1(2): 92-100.

Raghavan RK, Saunders AB, Goodin DG, Anderson GA, Harkin KR. Geospatial risk factors of canine American trypanosomiasis (Chagas disease) (42 cases: 2000-2012). Vector Borne Zoonotic Dis. 2015;15(10):602-10.

Ramírez JD, Hernández C, Montilla M, Zambrano P, Flórez AC, Parra E, Cucunubá ZM. First report of human *Trypanosoma cruzi* infection attributed to TcBat genotype. Zoonoses Public Health 2014;61:477-9.

Ramsey JM, Schofield CJ. Control of Chagas disease vectors. Salud Publica Mex. 2003;45(2):123-8.

- Reisenman CE, Gregory T, Guerenstein PG, Hildebrand JG. Feeding and defecation behavior of *Triatoma rubida* (Uhler, 1894) (Hemiptera: Reduviidae) under laboratory conditions, and its potential role as a vector of Chagas disease in Arizona, USA. Am J Trop Med Hyg. 2011;85(4):648-56.
- Reisenman CE, Lawrence G, Guerenstein PG, Gregory T, Dotson E, Hildebrand JG. Infection of kissing bugs with *Trypanosoma cruzi*, Tucson, Arizona, USA. Emerg Infect Dis. 2010;16(3):400-5.
- Ribeiro M, Nitz N, Santana C, Moraes A, Hagström L, Andrade R, Rios A, Sousa A, Dallago B, Gurgel-Gonçalves R, Hecht M. Sexual transmission of *Trypanosoma cruzi* in murine model. Exp Parasitol. 2016;162:1-6.
- Robertson LJ, Devleesschauwer B, Alarcón de Noya B, Noya González O, Torgerson PR. *Trypanosoma cruzi*: Time for international recognition as a foodborne parasite. PLoS Negl Trop Dis. 2016;10(6):e0004656.
- Rocha FL, Roque AL, de Lima JS, Cheida CC, Lemos FG, de Azevedo FC, Arrais RC, Bilac D, Herrera HM, Mourão G, Jansen AM. *Trypanosoma cruzi* infection in neotropical wild carnivores (Mammalia: Carnivora): at the top of the *T. cruzi* transmission chain. PLoS One. 2013;8(7):e67463.
- Rodríguez-Morales O, Ballinas-Verdugo MA, Alejandre-Aguilar R, Reyes PA, Arce-Fonseca M. *Trypanosoma cruzi* connatal transmission in dogs with Chagas disease: experimental case report. Vector Borne Zoonotic Dis. 2011;11(10):1365-70.
- Rosypal AC, Hill R, Lewis S, Braxton K, Zajac AM, Lindsay DS. *Toxoplasma gondii* and *Trypanosoma cruzi* antibodies in dogs from Virginia. Zoonoses Public Health. 2010;57(7-8):e76-80.
- Rosypal AC, Smith T, Alexander A, Weaver M, Stewart R, Houston A, Gerhold R, Van Why K, Dubey JP. Serologic survey of antibodies to *Trypanosoma cruzi* in coyotes and red foxes from Pennsylvania and Tennessee. J Zoo Wildl Med. 2014;45(4):991-3.
- Rosypal AC, Tripp S, Kinlaw C, Sharma RN, Stone D, Dubey JP. Seroprevalence of canine leishmaniasis and American trypanosomiasis in dogs from Grenada, West Indies. J Parasitol. 2010;96:228-9.
- Rowland ME, Maloney J, Cohen S, Yabsley MJ, Huang J, Kranz M, Green A, Dunn JR, Carpenter LR, Jones TF, Moncayo AC. Factors associated with *Trypanosoma cruzi* exposure among domestic canines in Tennessee. J Parasitol. 2010;96(3):547-51.
- Salazar R, Castillo-Neyra R, Tustin AW, Borrini-Mayorí K, Náquira C, Levy MZ. Bed bugs (*Cimex lectularius*) as vectors of *Trypanosoma cruzi*. Am J Trop Med Hyg. 2015;92(2):331-5.
- Sangenis LH, Nielebock MA, Santos CD, Silva MC, Bento GM. Chagas disease transmission by consumption of game meat: systematic review. Rev Bras Epidemiol. 2016;19(4):803-811.
- Santos FM, Lima WG, Gravel AS, Martins TA, Talvani A, Torres RM, Bahia MT. Cardiomyopathy prognosis after benznidazole treatment in chronic canine Chagas' disease. J Antimicrob Chemother. 2012;67(8):1987-95.

- Shadomy SV, Waring SC, Martins-Filho OA, Oliveira RC, Chappell CL. Combined use of enzyme-linked immunosorbent assay and flow cytometry to detect antibodies to *Trypanosoma cruzi* in domestic canines in Texas. Clin Diagn Lab Immunol. 2004;11(2):313-9.
- Shender L, Niemela M, Conrad P, Goldstein T, Mazet J. Habitat management to reduce human exposure to *Trypanosoma cruzi* and western conenose bugs (*Triatoma protracta*). Ecohealth. 2016;13(3):525-34.
- Shender LA, Lewis MD, Rejmanek D, Mazet JA. Molecular diversity of *Trypanosoma cruzi* detected in the vector *Triatoma protracta* from California, USA. PLoS Negl Trop Dis. 2016;10(1):e0004291.
- Shikanai-Yasuda MA, Carvalho NB. Oral transmission of Chagas disease. Clin Infect Dis. 2012;54(6):845-52.
- Strasen J, Williams T, Ertl G, Zoller T, Stich A, Ritter O. Epidemiology of Chagas disease in Europe: many calculations, little knowledge. Clin Res Cardiol. 2014;103(1):1-10.
- Suárez DC, Rey ÁP, Orduz ML, Prada RL, Tarazona Z. [Survival of *Trypanosoma cruzi* in experimentally contaminated drinks]. Biomedica. 2012;32(1):134-8.
- Tanowitz HB, Kirchhoff LV, Simon D, Morris SA, Weiss LM, Wittner M. Chagas' disease. Clin Microbiol Rev. 1992;5(4):400-19.
- Tarleton RL. Parasite persistence in the aetiology of Chagas disease. Int J Parasitol. 2001;31(5-6): 550-4.
- Tenney TD, Curtis-Robles R, Snowden KF, Hamer SA. Shelter dogs as sentinels for *Trypanosoma cruzi* transmission across Texas. Emerg Infect Dis. 2014;20(8):1323-6.
- Terriquez J, Klotz SA, Meister E, Klotz J, Schmidt J. Repellency of DEET, picaridin, and three essential oils to *Triatoma rubida* (Hemiptera: Reduviidae: Triatominae) J Med Entomol. 2013;50:664-7.
- Valente SA, da Costa Valente V, das Neves Pinto AY, de Jesus Barbosa César M, dos Santos MP, Miranda CO, Cuervo P, Fernandes O. Analysis of an acute Chagas disease outbreak in the Brazilian Amazon: human cases, triatomines, reservoir mammals and parasites. Trans R Soc Trop Med Hyg. 2009;103(3):291-7.
- Venegas-Pérez B, Martínez-Pueyo Á, Torres-Gaona GA, Herranz-Barcenas A. [Multiple mononeuritis and polyneuropathy in Chagas disease]. Rev Neurol. 2012;54(11):701-2.
- Viotti R, Alarcón de Noya B, Araujo-Jorge T, Grijalva MJ, Guhl F, López MC, Ramsey JM, Ribeiro I, Schijman AG, Sosa-Estani S, Torrico F, Gascon J; Latin American Network for Chagas Disease, NHEPACHA. Towards a paradigm shift in the treatment of chronic Chagas disease. Antimicrob Agents Chemother. 2014;58(2):635-9.
- Yabsley MJ, Noblet GP. Seroprevalence of *Trypanosoma cruzi* in raccoons from South Carolina and Georgia. J Wildl Dis. 2002;38(1):75-83.
- Yauri V, Castro-Sesquen YE, Verastegui M, Angulo N, Recuenco F, Cabello I, Malaga E, Bern C, Gavidia CM, Gilman RH. Domestic pig (*Sus scrofa*) as an animal model for experimental *Trypanosoma cruzi* infection. Am J Trop Med Hyg. 2016;94(5):1020-7.

- Wisnivesky-Colli C, Gurtler RE, Solarz ND, Lauricella MA, Segura EL, Epidemiological role of humans, dogs and cats in the transmission of *Trypanosoma cruzi* in a central area of Argentina. Rev Inst Med Trop Sao Paulo. 1985;27:346-53.
- Woods JP, Decker LS, Meinkoth J, Steurer S. Lymph node aspirate from a 4-month-old mastiff with weight loss, lymphadenopathy, and pyrexia. Vet Clin Pathol. 2000; 29: 137-9.
- Zingales B, Miles MA, Campbell DA, Tibayrenc M, Macedo AM, Teixeira MM, Schijman AG, Llewellyn MS, Lages-Silva E, Machado CR, Andrade SG, Sturm NR. The revised *Trypanosoma cruzi* subspecific nomenclature: rationale, epidemiological relevance and research applications. Infect Genet Evol. 2012;12(2):240-53.

*Link defunct